

Online Research @ Cardiff

This is an Open Access document downloaded from ORCA, Cardiff University's institutional repository: <https://orca.cardiff.ac.uk/id/eprint/111259/>

This is the author's version of a work that was submitted to / accepted for publication.

Citation for final published version:

Kousal, Bohdan, Kolarova, Hana, Meliska, Martin, Bydzovsky, Jan, Diblik, Pavel, Kulhanek, Jan, Votruba, Marcela ORCID: <https://orcid.org/0000-0002-7680-9135>, Honzik, Tomas and Liskova, Petra 2019. Peripapillary microcirculation in Leber hereditary optic neuropathy. Acta Ophthalmologica 97 (1) , e71-e76. 10.1111/aos.13817 file

Publishers page: <https://doi.org/10.1111/aos.13817>
<<https://doi.org/10.1111/aos.13817>>

Please note:

Changes made as a result of publishing processes such as copy-editing, formatting and page numbers may not be reflected in this version. For the definitive version of this publication, please refer to the published source. You are advised to consult the publisher's version if you wish to cite this paper.

This version is being made available in accordance with publisher policies.

See

<http://orca.cf.ac.uk/policies.html> for usage policies. Copyright and moral rights for publications made available in ORCA are retained by the copyright holders.



Acta Ophthalmologica

Peripapillary microcirculation in Leber hereditary optic neuropathy

Journal:	<i>Acta Ophthalmologica</i>
Manuscript ID	ACTA-17-10-1187.R1
Wiley - Manuscript type:	Original Article
Date Submitted by the Author:	n/a
Complete List of Authors:	<p>Kousal, Bohdan; First Faculty of Medicine, Charles University and General University Hospital in Prague, Department of Ophthalmology; First Faculty of Medicine, Charles University and General University Hospital in Prague, Department of Paediatrics and Adolescent Medicine</p> <p>Kolarova, Hana; First Faculty of Medicine, Charles University and General University Hospital in Prague, Department of Paediatrics and Adolescent Medicine</p> <p>Meliska, Martin; First Faculty of Medicine, Charles University and General University Hospital in Prague, Department of Ophthalmology</p> <p>Bydzovsky, Jan; First Faculty of Medicine, Charles University and General University Hospital in Prague, Department of Ophthalmology</p> <p>Diblik, Pavel; First Faculty of Medicine, Charles University and General University Hospital in Prague, Department of Ophthalmology</p> <p>Kulhanek, Jan; First Faculty of Medicine, Charles University and General University Hospital in Prague, Department of Paediatrics and Adolescent Medicine</p> <p>Votruba, Marcela; Cardiff University, School of Optometry & Visual Sciences; University Hospital of Wales, Cardiff Eye Unit</p> <p>Honzik, Tomas; First Faculty of Medicine, Charles University and General University Hospital in Prague, Department of Paediatrics and Adolescent Medicine</p> <p>Liskova, Petra; First Faculty of Medicine, Charles University and General University Hospital in Prague, Department of Ophthalmology; First Faculty of Medicine, Charles University and General University Hospital in Prague, Department of Paediatrics and Adolescent Medicine</p>
Keywords:	Leber hereditary optic neuropathy, mitochondrial, optical coherence tomography angiography, peripapillary microcirculation, microangiopathy

Peripapillary microcirculation in Leber hereditary optic neuropathy

Running title: Peripapillary microcirculation in LHON

Bohdan Kousal,^{1,2} Hana Kolarova,² Martin Meliska,¹ Jan Bydzovsky,¹ Pavel Diblik,¹ Jan Kulhanek,²
Marcela Votruba,^{3,4} Tomas Honzik² and Petra Liskova^{1,2}

¹Department of Ophthalmology, First Faculty of Medicine, Charles University and General University
Hospital in Prague, Prague, Czech Republic

²Department of Paediatrics and Adolescent Medicine, First Faculty of Medicine, Charles University
and General University Hospital in Prague, Prague, Czech Republic

³School of Optometry & Vision Sciences, Cardiff University, Cardiff, UK

⁴Cardiff Eye Unit, University Hospital of Wales, Cardiff, UK

Correspondence:

Petra Liskova, MD, PhD
Department of Pediatrics and Adolescent Medicine, First Faculty of Medicine, Charles University and
General University Hospital in Prague
Ke Karlovu 2, Praha 2, 128 08, Prague, Czech Republic
Tel: +420 22496 7139
E-mail address: petra.liskova@lf1.cuni.cz

ABSTRACT

Purpose: In this prospective observational comparative case series, we aimed to study the peripapillary capillary network with spectral-domain optical coherence tomography angiography (OCT-A; Spectralis OCT2, Heidelberg Engineering) in Leber hereditary optic neuropathy (LHON).

Methods: Twelve eyes of six individuals, of these three males (5 eyes) after clinical onset of visual impairment were imaged by OCT-A with scans centred on optic discs. Control group consisted of 6 eyes with no visual impairment.

Results: The three affected individuals lost vision 6 years (at age 22 years), 2 years and 3 months (at age 26 years) and 1 year and 2 months (at age 30 years) prior to OCT-A examination. All 5 affected eyes had alterations in density of the radial peripapillary microvascular network at the level of retinal nerve fibre layer, including an eye of a patient treated with idebenone that underwent almost full recovery (best corrected visual acuity 0.87). Interestingly, the other eye showed normal ocular findings 14 months after onset. Results of OCT-A examination in this eye were unfortunately inconclusive due to a delineation error. At the level of the ganglion cell layer differences could be also noted, but only in two severely affected individuals. There were no differences between unaffected mutation carriers and control eyes.

Conclusions: OCT-A scans confirmed that the peripapillary microvascular network is highly abnormal in eyes manifesting vision loss due to LHON. These findings support the hypothesis that microangiopathy contributes to the development of vision loss in this mitochondrial disorder.

Key words: Leber hereditary optic neuropathy – mitochondrial - optical coherence tomography angiography - peripapillary microcirculation - microangiopathy

INTRODUCTION

Leber hereditary optic neuropathy (LHON, OMIM #535000) is a rare disorder caused by mutations in mitochondrial DNA. It is the one of the most common inherited optic neuropathy with a reported prevalence of 31,000-50,000 (Spruijt et al. 2006; Puomila et al. 2007; Yu-Wai-Man et al. 2003; Gorman et al. 2015). The onset of symptoms occurs mainly in the second and third decade of life. Typically, there is a subacute loss of vision accompanied by optic disc hyperemia, pseudoedema, peripapillary blood vessel abnormalities such as telangiectasia and tortuosity, and swelling of the retinal nerve fibre layer (RNFL) (Meyerson et al. 2015, Hwang et al. 2017). As the disease progress to chronic atrophic phase, optic disc pallor develops reflecting the death of retinal ganglion cells (RGCs) (Mashima et al. 2003; Corajevic et al. 2017, Himori et al. 2017).

Optical coherence tomography angiography (OCT-A) provides high-resolution images of retinal and peripapillary capillaries by non-invasive visualization of vascular flow via motion contrast (de Carlo et al. 2015). This novel technique has several advantages over fluorescein angiography which has been the gold standard to evaluate retinal circulation in LHON patients (Smith et al. 1973; Nikoskelainen et al. 1977; Chalmers & Schapira 1999). Apart from greater resolution, OCT-A visualizes vascular structures in an arbitrarily selected depth of retinal layers without the need to administer a contrast agent (Spaide et al. 2015, Kiyota et al. 2017). To date, OCT-A imaging has been shown only in six genetically confirmed cases with visual loss due to LHON (De Rojas et al. 2016; Gaier et al. 2016; Ghasemi Falavarjani et al. 2016; Takayama et al. 2017).

The purpose of this study was to evaluate the radial peripapillary capillary network in a series of individuals affected by vision loss due to LHON and asymptomatic mitochondrial DNA (mtDNA) mutation carriers in comparison to control eyes, and thus to improve our understanding of the pathogenetic mechanisms involved in the disease development and to assess the utility of OCT-A in clinical management of individuals with pathogenic mtDNA mutations.

METHODS

Six individuals (12 eyes) from four families, all confirmed carriers of one the three prevalent pathogenic LHON mtDNA mutations (Table 1) and 6 healthy control eyes of three unrelated individuals were enrolled into the study.

All subjects underwent ocular examination including measurement of best corrected visual acuity (BCVA) using Early Treatment Diabetic Retinopathy Study charts and extrapolated into decimal values. Visual field was assessed using standard automated perimeter (M-700 Medmont International, Vermont, Australia). Axial length was measured by IOLMaster 500 (Carl Zeiss Meditec AG, Jena, Germany). The normal range, as established in younger adults, was taken as 23.60 ± 1.15 mm (Tsai et al. 1992). Next, we performed spectral-domain OCT (SD-OCT) (Spectralis, Heidelberg Engineering GmbH, Heidelberg, Germany) of the macula and peripapillary retinal nerve fibre layer (RNFL) thickness measurements by circular scans 3.5-3.6 mm in diameter around the optic disc. The normal range of global RNFL thickness was regarded as 97.41 ± 11.73 μ m in children and 97.52 ± 9.83 μ m in adults. Temporal quadrant normal values were considered as 90.44 ± 20.49 μ m in children and 83.65 ± 14.98 μ m in adults (Chung et al. 2016). Colour vision was tested using Lanthony desaturated 15 hue test (more than one major crossing was considered as abnormal) (Shoji et al. 2009) and contrast sensitivity with Pelli-Robson charts (values <1.50 were regarded as abnormal) (Leat et al. 1999).

OCT-A (Spectralis OCT2, Heidelberg Engineering GmbH, Heidelberg, Germany) was performed between February and April 2017 by one skilled technician (MM). The scans with a 3x3 mm field of view were centred on the optic disc. Images from several depths were compared between eyes.

The study followed the Helsinki Declaration and all individuals or their legal representatives signed informed consent.

RESULTS

Basic demographic characteristics and clinical details of the study participants are provided in Table 1.

Five individuals (1, 2, 4-6) harboured m.11778G>A in a homoplasmic state, individual 3 was

homoplasmic for m.14484T>C (Table 1). Patient 2 is a brother of an unaffected carrier 5 and subject 4 is a son of individual 6.

The clinical course of LHON in individuals 1 and 2 was typical, with bilateral sequential visual loss resulting into RNFL thinning more pronounced in the temporal quadrant, visible optic disc pallor, visual field defects (Fig. 1A-D), decreased contrast sensitivity and colour vision deficiency (Table 1).

Patient 3 experienced visual loss in the left eye at the age of 29 years and 3 months. 27 days after the onset BCVA was 0.032 with profound visual field loss (Fig. 2D), colour vision defects and contrast sensitivity decrease. Pseudoedema of the left optic disc was documented by SD-OCT (Fig. 2F-H). In the right eye clinical findings were normal with BCVA 1.0 and no decrease in contrast sensitivity or colour vision deficiency. A mild central visual field defect was detected, which was attributed to a learning curve (Figure 2C). LHON diagnosis was confirmed by molecular genetic testing and idebenone treatment (900 mg/day) started 27 days after the onset. The left eye recovered significantly and at the point of OCT-A examination, 14 months after disease manifestation, BCVA improved to 0.87 and only few mild central visual field defects could be documented (Fig. 1F). Significant RNFL thinning confirmed atrophy of the left optic disc (Table 1, Fig. 1F). Examination of the right eye showed no pathology (Fig. 1E). Consistent with high myopia the axial length in this patient was bilaterally above the normal limits.

Subjects 4 was 11 years old at the time of OCT-A examination. He tested positive for the presence of m.11778G>A after LHON manifestation in his younger brother in whom OCT-A imaging could not be reliably performed due to age. Neither he nor his parents noticed any decrease of BCVA at any point. Consistent with this his ocular examination was normal (Table 1, Fig. 1G, H). Individuals 5 and 6, also carriers of m.11778G>A, had also completely normal ocular findings including RNFL measurements (Table 1, Fig. 1I-L).

OCT-A demonstrated peripapillary capillary dropout at the level of RNFL, i.e. from the internal limiting membrane (ILM) to RNFL posterior boundary in all eyes with LHON manifestation (i.e. both eyes of individuals 1, 2 and the left eye of individual 3) (Fig. 1A-D, F). Because of problems with automatic peripapillary delineation of RNFL (without the possibility of manual correction) in the right

eye of individual 3, we had to decentre the scan slightly temporally. Therefore, comparison with other scans was not reliable (Fig. 1E).

At the level of ganglion cell layer (GCL) differences could be also noted but only in the two severely affected individuals 1 and 2 (Supplementary Fig. 1). No major abnormalities were observed in microvascularization between the inner and outer plexiform layer (Supplementary Fig. 1). In the left eye of individual 2 OCT-A imaging suggested possible capillary drop out in the deep vascular plexus, in contrast to the clinically more severely affected fellow eye. We have concluded that this is most likely to be an artefact as the vessel density in all quadrants appeared similar. Overall the vascular network, plotted from total retina (ILM to Bruch membrane) demonstrated differences between the affected eyes and normal controls with a reduction of capillary density corresponding to the disease severity (Supplementary Fig. 1).

DISCUSSION

OCT-A is a novel, safe and rapid method that offers dissection of optic disc vascular perfusion and thus may help to differentiate various types of optic nerve disorders. To the best of our knowledge, this is the first study evaluating capillary network by OCT-A in a series of individuals carrying mtDNA mutations causing LHON, including three affected subjects and three unaffected carriers. Previously the microvascular network visualized by OCT-A has been reported in six cases with manifest visual impairment due to LHON (De Rojas et al. 2016; Gaier et al. 2016; Ghasemi Falavarjani et al. 2016; Takayama et al. 2017).

We have documented reduction in radial peripapillary microvascular network in all 5 affected eyes of three individuals. A reduction of the peripapillary microvascular network can also be observed in other chronic optic neuropathies. In the LHON patients reported herein in the chronic phase of the disease capillary dropout was restricted to the RNFL and RGC layer, which maybe an important factor in differential diagnosis in unsolved cases with optic atrophy, as for example in patients with multiple sclerosis alterations of both the superficial and deep vascular plexus have been reported (Feucht et al. 2018).

The limitations of the current study are that quantitative assessment of capillary densities could not be performed because of lack of available software. Also, due to the impossibility of performing the OCT-A repeatedly we cannot comment on artefacts and variability in between different examinations. There are several theories as to how mitochondrial dysfunction may influence blood flow, including a direct effect on endothelial cell and vascular smooth muscle viability (Chiong et al. 2014; Goveia et al. 2014). Unfortunately, we were not able to image a patient in the acute phase of LHON due to the rarity of the condition. A previous study using OCT-A in a carrier of m.11778G>A with optic disc pseudoedema has however shown microangiopathy in the fellow, subclinical eye suggesting that OCT-A may serve as a useful ancillary diagnostic tool to support early diagnosis, thus maximizing the chance for successful therapeutic intervention (Gaier et al. 2016). Hence we believe that current evidence supports the hypothesis that microangiopathy contributes to the visual loss in LHON. Apart from OCT-A imaging we also document the disease course in an individual with unilateral LHON 14 months after the disease onset, which is a rare finding, described in the literature only in a few adult cases (Jacobson et al. 1998; Dandekar et al. 2002; Nagai et al. 2005; Sugisaka et al. 2007). Twenty-seven days after the disease manifestation, there was a significant increase of RNFL thickness in superior, inferior and nasal quadrants while in the temporal quadrant it was within the normal range. This is in line with most recent prospective observations (Hwang et al. 2017). In conclusion, OCT-A results confirm that optic neuropathy in LHON patients is associated with decreased microcirculation primarily in the RNFL and RGC layer. Studies with larger sample sizes are necessary to assess the clinical usefulness of OCT-A in individuals with pathogenic mutations in mtDNA in terms of disease onset prediction, differential diagnosis and recovery. Results of OCT-A imaging in LHON patients in this and previous studies raise the expectation that the method could be used in diagnosing and monitoring function and RGC apoptosis, and thus further aid the unravelling of the pathogenesis of mitochondrial disorders.

ACKNOWLEDGEMENTS

This work was supported by the AZV 16-32341A and SVV UK 260367/2017. Institutional support was provided by UNCE 204064 and PROGRES-Q26/LF1 programs of the Charles University. The authors would like to thank Dr. Vladimir Liska (Department of Ophthalmology, Litomysl Hospital) and Dr. Marie Ceska Burdova (University Hospital Motol, Prague) for patient referrals.

For Peer Review

REFERENCES

Chalmers RM & Schapira AH (1999): Clinical, biochemical and molecular genetic features of Leber's hereditary optic neuropathy. *Biochim Biophys Acta* **1410**: 147-158.

Chiong M, Cartes-Saavedra B, Norambuena-Soto I, Mondaca-Ruff D, Morales PE, García-Miguel M & Mellado R (2014): Mitochondrial metabolism and the control of vascular smooth muscle cell proliferation. *Front Cell Dev Biol* **2**: 72.

Chung HK, Han YK, Oh S & Kim SH (2016): Comparison of optical coherence tomography measurement reproducibility between children and adults. *PLoS ONE* **11**: e0147448.

Corajevic N, Larsen M & Rönnbäck C (2017): Thickness mapping of individual retinal layers and sectors by Spectralis SD-OCT in Autosomal Dominant Optic Atrophy. *Acta Ophthalmol* **95**. [Epub ahead of print].

Dandekar SS, Graham EM & Plant GT (2002): Ladies with Leber's hereditary optic neuropathy: an atypical disease. *Eur J Ophthalmol* **12**: 537-541.

de Carlo TE, Romano A, Waheed NK & Duker JS (2015): A review of optical coherence tomography angiography (OCTA). *Int J Retina Vitreous* **1**: 5.

De Rojas JO, Rasool N, Chen RW, Horowitz J & Odel JG (2016): Optical coherence tomography angiography in Leber hereditary optic neuropathy. *Neurology* **87**: 2065-2066.

Feucht N, Maier M, Lepennetier G et al. (2018): Optical coherence tomography angiography indicates associations of the retinal vascular network and disease activity in multiple sclerosis. *Mult Scler*. [Epub ahead of print].

Gaier ED, Gittinger JW, Cestari DM & Miller JB (2016): Peripapillary capillary dilation in Leber hereditary optic neuropathy revealed by optical coherence tomographic angiography. *JAMA Ophthalmol* **134**: 1332-1334.

Ghasemi Falavarjani K, Tian JJ, Akil H, Garcia GA, Sadda SR & Sadun AA (2016): Swept-source optical coherence tomography angiography of the optic disk in optic neuropathy. *Retina* **36**: S168-S177.

Gorman GS, Schaefer AM, Ng Y et al. (2015): Prevalence of nuclear and mitochondrial DNA mutations related to adult mitochondrial disease. *Ann Neurol* **77**: 753-759.

- Goveia J, Stapor P & Carmeliet P (2014): Principles of targeting endothelial cell metabolism to treat angiogenesis and endothelial cell dysfunction in disease. *EMBO Mol Med* **6**: 1105-1120.
- Himori N, Kunikata H, Inoue M, Takeshita T, Nishiguchi KM & Nakazawa T (2017): Optic nerve head microcirculation in autosomal dominant optic atrophy and normal-tension glaucoma. *Acta Ophthalmol* **95**: e799–e800.
- Hwang TJ, Karanjia R, Moraes-Filho MN et al. (2017): Natural history of conversion of Leber's hereditary optic neuropathy: A prospective case series. *Ophthalmology* **124**: 843-850.
- Jacobson DM, Stone EM, Miller NR, Pollock SC, Fletcher WA, McNussen PJ & Martin TJ (1998): Relative afferent pupillary defects in patients with Leber hereditary optic neuropathy and unilateral visual loss. *Am J Ophthalmol* **126**: 291-295.
- Kiyota N, Kunikata H, Takahashi S, Shiga Y, Omodaka K & Nakazawa T (2017): Factors associated with deep circulation in the peripapillary chorioretinal atrophy zone in normal-tension glaucoma with myopic disc. *Acta Ophthalmol* **95**. [Epub ahead of print].
- Leat SJ, Legge GE & Bullimore MA (1999): What is low vision? A re-evaluation of definitions. *Optom Vis Sci* **76**: 198-211.
- Mashima Y, Kimura I, Yamamoto Y, Ohde H, Ohtake Y, Tanino T, Tomita G & Oguchi Y (2003): Optic disc excavation in the atrophic stage of Leber's hereditary optic neuropathy: comparison with normal tension glaucoma. *Graefes Arch Clin Exp Ophthalmol* **241**: 75-80.
- Meyerson C, Van Stavern G & McClelland C (2015): Leber hereditary optic neuropathy: current perspectives. *Clin Ophthalmol* **9**: 1165-1176.
- Nagai A, Nakamura M, Kusuvara S, Kanamori A & Negi A (2005): Unilateral manifestation of Leber's hereditary optic neuropathy after blunt ocular trauma. *Jpn J Ophthalmol* **49**: 65-67.
- Nikoskelainen E, Sogg RL, Rosenthal AR, Friberg TR & Dorfman LJ (1977): The early phase in Leber hereditary optic atrophy. *Arch Ophthalmol* **95**: 969-678.
- Puomila A, Hämäläinen P, Kivioja S, Savontaus ML, Koivumäki S, Huoponen K & Nikoskelainen E (2007): Epidemiology and penetrance of Leber hereditary optic neuropathy in Finland. *Eur J Hum Genet* **15**: 1079-1089.

Shoji T, Sakurai Y, Chihara E, Nishikawa S & Omae K (2009): Reference intervals and discrimination values of the Lanthony desaturated D-15 panel test in young to middle-aged Japanese army officials: the Okubo Color Study Report 1. *Eye (Lond)* **23**: 1329-1335.

Smith J, Hoyt W & Susac J (1973): Ocular fundus in acute Leber optic neuropathy. *Arch Ophthalmol* **90**: 349-354.

Spaide RF, Fujimoto JG & Waheed NK (2015): Image artifacts in optical coherence angiography. *Retina* **35**: 2163-2180.

Spruijt L, Kolbach DN, de Coo RF, Plomp AS, Bauer NJ, Smeets HJ & de Die-Smulders CE (2006): Influence of mutation type on clinical expression of Leber hereditary optic neuropathy. *Am J Ophthalmol* **141**: 676-682.

Sugisaka E, Ohde H, Shinoda K & Mashima Y (2007): Woman with atypical unilateral Leber's hereditary optic neuropathy with visual improvement. *Clin Exp Ophthalmol* **35**: 868-870.

Takayama K, Ito Y, Kaneko H, Kataoka K, Ra E & Terasaki H (2017): Optical coherence tomography angiography in Leber hereditary optic neuropathy. *Acta Ophthalmol* **95**: e344-e345.

Tsai CS, Ritch R, Shin DH, Wan JY & Chi T (1992): Age-related decline of disc rim area in visually normal subjects. *Ophthalmology* **99**: 29-35.

Yu-Wai-Man P, Griffiths PG, Brown DT, Howell N, Turnbull DM & Chinnery PF (2003): The epidemiology of Leber hereditary optic neuropathy in the North East of England. *Am J Hum Genet* **72**: 333-339.

FIGURE LEGENDS

Figure 1. High resolution reconstruction of the peripapillary vascular network within the retinal nerve fibre layer (RNFL) in subjects carrying mutations causing Leber hereditary optic neuropathy (LHON) and healthy controls. Right and left eye is shown for each individual comprising of an OCT-A image, RNFL measurements plotted against SD-OCT internal normative database (red band pathological values, yellow borderline, green normal thickness) and 22° central visual field established by automated perimetry. In case 1 and 2 with severe LHON there is an apparent bilateral capillary dropout (arrows) corresponding to pathological RNFL temporal thinning and visual field loss (A-D). In individual 3 with unilateral LHON presentation 14 months after the onset, right eye scans centred on the papilla could not be obtained due to a delineation error, slight decentring temporally suggests capillary dropout, however it cannot be excluded that this is due to an artefact, RNFL and visual field are normal (E); capillary dropout can be noticed in the affected left eye showing also RNFL thinning and mild visual field defects (F). Normal radial peripapillary network, RNFL and visual field in three unaffected mtDNA carriers (individuals 4, 5 and 6) (G-L) and healthy controls (M-S).

Figure 2. Optic head nerve imaging in individual 3, 27 days after presenting with vision loss due to Leber hereditary optic neuropathy. Photographs of the right (A) and left (B) optic nerve head, note blurred edges indicating pseudoedema in the left eye. Visual field 22° from central fixation in the right eye (C) evaluated as normal, while in the left eye (D), profound defects were documented. Retinal nerve fibre layer measurements showed normal curve in the right eye (E) and significant increase in thickness in the left eye (F) in the superior, inferior and nasal quadrant. Horizontal (G) and vertical (H) SD-OCT cross-sectional images of the left optic head nerve and its peripapillary area. Note severe swelling except for the temporal quadrant.

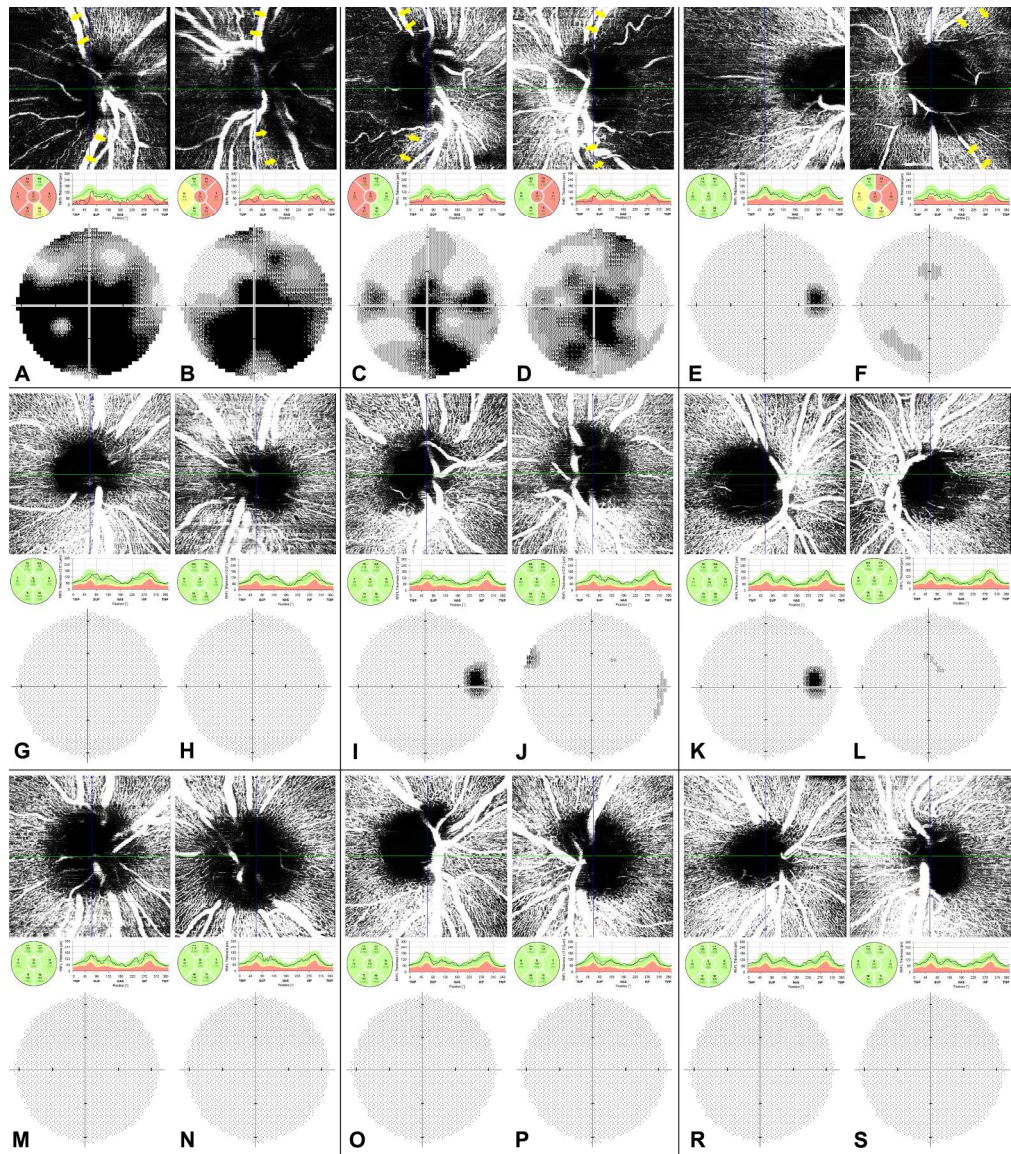

Figure 1. High resolution reconstruction of the peripapillary vascular network within the retinal nerve fibre layer (RNFL) in subjects carrying mutations causing Leber hereditary optic neuropathy (LHON) and healthy controls. Right and left eye is shown for each individual comprising of an OCT-A image, RNFL measurements plotted against SD-OCT internal normative database (red band pathological values, yellow borderline, green normal thickness) and 22° central visual field established by automated perimetry. In case 1 and 2 with severe LHON there is an apparent bilateral capillary dropout (arrows) corresponding to pathological RNFL temporal thinning and visual field loss (A-D). In individual 3 with unilateral LHON presentation 14 months after the onset, right eye scans centred on the papilla could not be obtained due to a delineation error, slight decentring temporally suggests capillary dropout, however it cannot be excluded that this is due to an artefact, RNFL and visual field are normal (E); capillary dropout can be noticed in the affected left eye showing also RNFL thinning and mild visual field defects (F). Normal radial peripapillary network, RNFL and visual field in three unaffected mtDNA carriers (individuals 4, 5 and 6) (G-L) and healthy controls (M-S).

979x1121mm (72 x 72 DPI)

For Peer Review

1
2
3
4
5
6
7
8
9
10
11
12
13
14
15
16
17
18
19
20
21
22
23
24
25
26
27
28
29
30
31
32
33
34
35
36
37
38
39
40
41
42
43
44
45
46
47
48
49
50
51
52
53
54
55
56
57
58
59
60

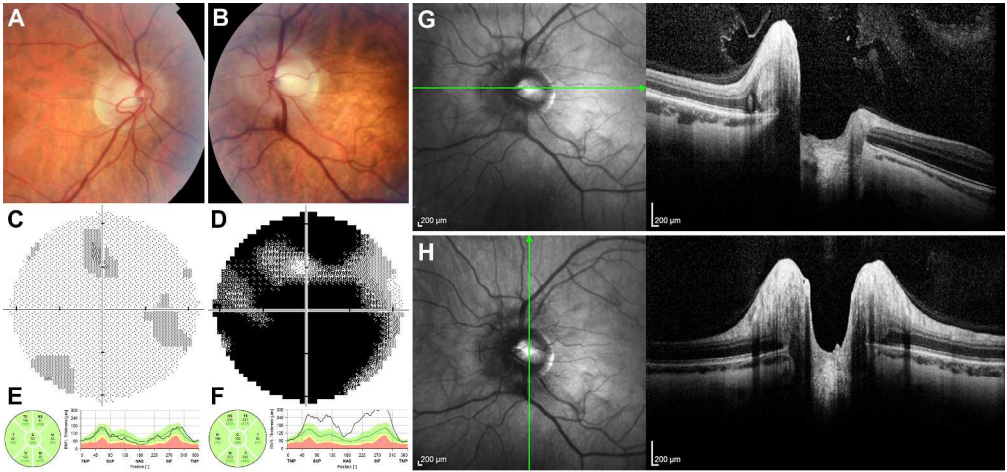

Figure 2. Optic head nerve imaging in individual 3, 27 days after presenting with vision loss due to Leber hereditary optic neuropathy. Photographs of the right (A) and left (B) optic nerve head, note blurred edges indicating pseudoedema in the left eye. Visual field 22° from central fixation in the right eye (C) evaluated as normal, while in the left eye (D), profound defects were documented. Retinal nerve fibre layer measurements showed normal curve in the right eye (E) and significant increase in thickness in the left eye (F) in the superior, inferior and nasal quadrant. Horizontal (G) and vertical (H) SD-OCT cross-sectional images of the left optic head nerve and its peripapillary area. Note severe swelling except for the temporal quadrant.

1490x695mm (72 x 72 DPI)

Table 1 Clinical and demographical details of subjects carrying mutations causing Leber hereditary optic neuropathy included into the study. Pathological values are shown in bold.

ID/gender/ age	Mutation	Idebenone treatment/ start after the onset	Onset		Time span after onset	RNFL global/temporal quadrant (µm)		Axial length (mm)		Subjective refractive error (DS)		BCVA		Colour vision		Contrast sensitivity		Optic head nerve description	
			RE	LE		RE	LE	RE	LE	RE	LE	RE	LE	RE	LE	RE	LE	RE	LE
1/M/ 26 yrs	m.11778G>A	N	19 yrs + 8 mon	20 yrs + 2 mon	6 yrs	47/18	53/34	23.62	23.61	0	0	CF	0.016	D	D	D	0.00	Pallor more pronounced temporally	Pallor more pronounced temporally
2/M/ 22 yrs	m.11778G>A	Y/22 mon	20 yrs + 1 mon	20 yrs + 2 mon	2 yrs + 3 mon	58/23	62/23	22.99	22.96	0	0	0.05	0.05	D	D	0.75	0.75	Temporal pallor	Temporal pallor
3/M/ 30 yrs	m.14484T>C	Y/1 mon	N	29 yrs + 3 mon	1 yrs + 2 mon	93/82	63/39	26.78	26.62	-6.0	-6.0	1.0	0.87	P	D	1.65	1.20	Normal	Temporal pallor
4/M/ 11 yrs	m.11778G>A	N	N	N	N/A	100/70	101/72	22.47	22.56	0	0	1.0	1.0	P	P	1.65	1.65	Normal	Normal
5/M/ 18 yrs	m.11778G>A	N	N	N	N/A	97/72	102/72	23.67	23.70	0	0	1.0	1.0	P	P	1.50	1.50	Normal	Normal
6/F/ 41 yrs	m.11778G>A	N	N	N	N/A	96/71	90/73	25.01	25.89	-2.5	-4.0	1.0	1.0	P	P	1.65	1.65	Normal	Normal

M = male, F = female, yrs = years, mon = months, Y = yes, N = none, N/A = not applicable, UA = unavailable data, RE = right eye, LE = left eye, RNFL = retinal nerve fibre layer, DS = dioptre sphere, BCVA = best corrected visual acuity, CF = counting fingers, D = defect, P = pass